# Federal State Budgetary Educational Institution of Higher Education "Privolzhsky Research Medical University" Ministry of Health of the Russian Federation

# BANK OF ASSESSMENT TOOLS FOR DISCIPLINE RADIATION DIAGNOSTICS

Training program (specialty): 31.05.03 "DENTISTRY"

Department of Oncology, Radiation Therapy and Radiation Diagnostics

Mode of study **FULL-TIME** 

Nizhniy Novgorod 2021

#### 1. Bank of assessment tools for the current monitoring of academic performance, mid-term assessment of students in the discipline

This Bank of Assessment Tools (BAT) for the discipline "Radiation Diagnostics" is an integral appendix to the working program of the discipline "Radiation Diagnostics". All the details of the approval submitted in the WPD for this discipline apply to this BAT.

#### 2. List of assessment tools

The following assessment tools are used to determine the quality of mastering the academic

material by students in the discipline:

IIIat	material by students in the discipline.			
No.	Assessment tool	Brief description of the assessment tool	Presentation of the assessment tool in the BAT	
1	Test №1-60	A system of standardized tasks that allows you to automate the procedure for measuring the level of knowledge and skills of a student	Test fund assignments	
2	Situational tasks №1-10	A method of control that allows you to assess the criticality of thinking and the degree of assimilation of the material, the ability to apply theoretical knowledge in practice.	Task List	

### Approximate list of assessment tools (select the one you need)

No	Name of assessment tool	Brief description of the assessment tool	Presentation of assessment tool in the bank
1	Test №1-60	A system of standardized tasks that allows you to automate the procedure for measuring the level of knowledge and skills of a student	Test fund assignments
2	Situational tasks №1-10	A method of control that allows you to assess the criticality of thinking and the degree of	Task List

	assimilation of the material, the ability to apply	
	theoretical knowledge in practice.	

# 3. A list of competencies indicating the stages of their formation in the process of mastering the educational program and the types of evaluation tools

Code and formulation of competence*	Stage of competence formation	Controlled sections of the discipline	Assessment tools
UC-1, GPC-1, GPC -2, GPC -5, GPC -9	Input	Introduction to radiation diagnostics. Biological bases of the impact of different types of radiation. Basic methods for obtaining medical images. General issues of radiation diagnostics. Fundamentals of X-ray semiotics of the pathology of various organs and systems Particular issues of radiation diagnostics. Radiation diagnosis of diseases of the lungs and mediastinum. Radiation syndromes of lung injury. Radiation signs of diseases of the digestive system. Radiation signs of traumatic injuries of bones and joints.	
UC-1, GPC-1, GPC -2, GPC -5, GPC -9	Intermediate	Introduction to radiation diagnostics. Biological bases of the impact of different types of radiation. Basic methods for obtaining medical images. General issues of radiation diagnostics. Fundamentals of X-ray semiotics of the pathology of various organs and systems Particular issues of radiation diagnostics. Radiation diagnosis of diseases of the lungs and mediastinum. Radiation syndromes of lung injury. Radiation signs of diseases of the digestive system. Radiation signs of traumatic injuries of bones and joints.	

### 4. The content of the assessment tools of entry, current control

Entry /current control is carried out by the discipline teacher when conducting classes in the form of: assessment tool 1, assessment tool 2, etc. (list the forms, for example, control work, organization of a discussion, round table, abstract, etc.)

The input is carried out by the teacher of the discipline when conducting classes in the form of: testing (20 randomly selected tests and situational tasks in accordance with the topic of the current lesson)

- 4.1. Tasks for the assessment of *competence* « UC-1, GPC-1, GPC -2, GPC -5, GPC -9» (specify the competence code):
- 1. W.K. roentgen discovered the radiation that was later named after him in

1895 1890

1900

1905

2. the greatest radiation exposure is produced by fluoroscopy with fluorescent screen fluorography fluoroscopy with uri

3. which organs and tissues of a patient need primary protection from ionizing radiation?

bone marrow, gonads

thyroid gland

mammary gland

leather

4. radiography is based on the property of X-rays to induce

photochemical changes

fluorescence

ionization of the medium

biological effect

5. lateroscopy is performed in the position of the patient

supine or lateral with horizontal arms

and vertical arms on

the abdomen and vertical arms

on the back and vertical arms

6. barium sulfate used for contrast contrast enhancement

oesophagus, stomach, intestine

retroperitoneal

cavity systems kidney

pleural cavity

7. contrast agents

are used for examination of blood vessels

water-soluble iodine-containing

salts of heavy metals

gaseous

fat-soluble iodine-containing

8. ultrasound is

mechanical vibrations of the medium

infrared radiation

electromagnetic radiation

photon flux

9. in positron emission tomography radiation is recorded

gamma

alpha

beta

positron

10. computed tomography X-ray is most informative for the examination of

mediastinal lymph nodes cardiac pulsation diaphragm motility

11. the main way to study radial bone morphology in normal and pathological conditions radiography

x-ray computed tomography mri

ultrasound

12. bronchography allows to study

bronchi

pulmonary parenchyma

pleura of

mediastinum

13. rib-diaphragmatic sinuses normally have the following shape

acute-angled

rectangular

obtuse-angled

14. displacement of mediastinal organs is determined by

trachea and mediastinal boundaries

left heart boundary

right heart boundary

clavicle position

15. left diaphragm dome is located in relation to the right diaphragm dome

one rib (intercostal space) lower

at the same level

one rib (intercostal space) higher

lower on inhalation, higher on exhalation

16. in atelectasis of the lung lobe radiologically:

the mediastinum is displaced towards the lesion;

the mediastinum is displaced towards the healthy lung;

the mediastinum is not displaced;

any of the above is possible.

17. Diaphragm in peripheral lung cancer

unchanged

pushed down

its dome is offset upwards

on the affected side is deformed

18. normally the upper pole of the right kidney is lower than that of the left kidney.

1-2 cm

lower by 3-4 cm.

5-6 cm

lower by 10 cm.

19. ultrasound examination of the kidneys can determine:

size, shape, localisation of the calyx-pelvis system and the magnitude of the renal blood flow

size of renal blood flow

function of renal tubules and renal tubules

size, shape, localization of renal calyx-lobule system

20. the articular gap gives on the radiograph:

lumen

fade line

are not differentiated

minor focal shadows

21. thoracic fluoroscopy allows to study mobility of the diaphragm pulmonary pattern state of the interlobar pleura

22. the most informative technique for bronchiectasis detection is

bronchography

X-ray

tomography

23. pulmonary pattern is a reflection of

blood vessels of

connective tissue of lung

bronchi

lymphatic vessels

24. a small amount of fluid in the pericardial cavity can be detected by

ultrasound

X-ray

fluoroscopy

X-ray tomography

25. the normal right cardio-diaphragmatic angle is

acute

obtuse

direct

26. displacement of mediastinal organs to the side of the lesion is characteristic of

atelectasis of the lung

exudative pleuritis

diaphragmatic hernia

pneumonia

hydropneumothorax.

27. total darkening of pulmonary field without displacement of mediastinal organs is characteristic

for

pneumonia

pulmonary cirrhosis

exudative pleurisy

pulmonary atelectasis

28. shift of the mediastinum to the healthy side is characteristic of

exudative pleuritis

central

lung

cancer

atelectasis lobe

#### chronic pneumonia

29. If pneumothorax is suspected, a chest X-ray is taken exhale on inhalation without breath-holding

30. mobility of diaphragmatic cupula in pulmonary emphysema

not changed not changed increased sharply increased

31. the most effective method of chronic bronchitis diagnosis is bronchography and bronchoscopy radiography tomography

32. total exudative pleurisy the darkening has homogeneous nature heterogeneous nature homogeneous or heterogeneous nature

33. drained lung abscess radiologically looks like a bordered lumen with darkening around it, with a level of fluid; a bordered lumen in the lung tissue; diffuse darkening of the lung field; homogeneous round-shaped darkening in the lung.

34. when lobular bronchial cancer is suspected, X-rays should be followed by CT scan angiopulmonography bronchial artery angiography bronchography

35. Characteristic symptoms of central bronchial cancer that can be revealed by bronchography include all the following, except for bronchial lumen unchanged large-calibre bronchial amputation conical bronchial stump concentric bronchial narrowing

36. pneumothorax on radiological examination refers to: extensive lucidity syndrome total darkening syndrome ring-shaped shadow syndrome

37. surrounding lung tissue in peripheral lung cancer sometimes has a thick track from the tumour to the root; it does not change and often has focal shadows around it.

38. enlargement of lung roots is caused by enlarged lymph nodes

bronchopulmonary group bifurcation group tracheobronchial group paratracheal group

39. most often occurs with abscesses staphylococcal pneumonia hypostatic pneumonia round pneumonia eosinophilic pneumonia

40. The structure and contours of a peripheral cancer are better defined on the tomograms on plain radiographs in straight projection on lateral view radiographs on fluorograms

41.The abdominal segment of the oesophagus, which looks like a "mouse's tail", is described as a characteristic feature of for achalasia of the cardia in scleroderma in cardioesophageal cancer in epiphrenal diverticula

- 42. Persistent narrowing of the oesophagus up to 5 cm with irregular contours and rigid walls, oesophageal permeability, lack of normal topography mucous membranes with fold rupture symptom radiological symptoms endophytic cancer esophagospasm scar stricture secondary esophageal changes in chronic mediastinitis
- 43. a technique that clarifies the spread of tumour infiltration of the oesophageal wall is computed tomography oesophageal barium-suspended oesophagus multiprojection study double esophageal contrast esophageal examination with pharmacological relaxants
- 44. The X-ray symptoms of intestinal obstruction are: the totality of the symptoms listed. levels of fluid in the intestinal loops; lack of passage of contrast agent; irregular dilatation of intestinal loops;
- 45. the first radiological symptoms of intestinal obstruction appear In 2.5-3 hours
  After 1-1.5 h
  In 1.5-2.5 h
  After 4-5 hours

46. basic radiological examination techniques of the oesophagus, stomach, intestines: X-ray, fluoroscopy, polygraphy fluoroscopy, roentgenography, fluorography fluoroscopy, roentgenography, tomography

47. radiological signs of ulcer:

ulcer "niche", inflammatory shaft, convergence, hypersecretion, regional spasm, accelerated progression of barium suspension in ulcer area, local soreness

ulcer "niche", inflammatory shaft, convergence of mucosal folds, mucosal

folds entering "niche", hypersecretion, regional spasm, accelerated progression of barium suspension in ulcerous area, local soreness

ulcerous "niche", inflammatory shaft, rigidity of wall, convergence of mucosal folds into "niche", hypersecretion, regional spasm in ulcerous area, local soreness

48. the stomach is enlarged with fluid on an empty stomach, the small curvature of the antrum is shortened, the pyloro-duodenal area is hypermotile, the pylorus is narrowed, asymmetrical, the bulb of the duodenum is deformed, gastric emptying is slow, these symptoms are typical for ulcerative stenosis of the pylorus for endophytic cancer

for endopriyue cancer

for antral rigid gastritis

for congenital pylorostenosis

49. The gastric antrum is concentrically narrowed, irregular, the walls rigid, the pylorus gaping, no mucosal folds visible. this pattern is characteristic of for endophytic cancer for ulcerative stenosis of the pylorus for antral rigid gastritis for squeezing the stomach from outside

50. Gallbladder concretions on ultrasound are defined as: hyperechogenic masses with a clear contour and acoustic shadow Hypoechogenic masses with clear contours and acoustic shadow multichamber heterogeneous echostructures with clear contours, deforming contours of a gallbladder

51. the most informative method of biliary system study in cholelithiasis is ultrasound scan
Cholangiography
by intravenous cholecystholangiography
infusion chollegraphy

52. the most informative technique in case of suspected liver tumor affection is x-ray computed tomography abdominal plain radiography contrast study of biliary system scintigraphy

53. the leading mode of investigation in nephroptosis is Excretory urography vertical ultrasound retrograde pyelography review radiography

54. kidneys in a healthy subject are at the level of

12-th thoracic and 1-2nd lumbar vertebrae

8-10th thoracic vertebrae

1-5th lumbar vertebrae

4-5th lumbar vertebra

55. urinary tract radiographs show the shadow of the bladder detected rarely detected always detected never detected excellent detected

56. a reliable radiological sign of gastroduodenal ulcer perforation is: presence of free gas in the abdominal cavity high standing of the diaphragm of the cloiber cup enlarged gastric gas bladder

57. in the case of suspected perforative gastric ulcer the first stage of investigation should be: abdominal radiograph + esophagogastroduodenoscopy gastric fluoroscopy with barium suspension + esophagogastroduodenoscopy laparoscopy

58. Doppler ultrasound examines blood flow organ structure organ function

59. the main method of radial diagnosis of intestinal obstruction is radiological; radioisotopic; echographic;

ctmrt

60. signs of diverticula:

The shadow of the diverticulum always extends beyond the shadow of the contrasted organ, the mucosal folds are cut off

The shadow of the contrasted ends of the diverticulum always extends beyond the shadow of the contrasted organ, the mucosal folds enter the diverticulum

The shadow of the diverticulum does not extend beyond the shadow of the contrasted organ, the mucosal folds enter the diverticulum

The first answer is correct.

4.2. Situational tasks for assessing competencies « UC-1, GPC-1, GPC -2, GPC -5, GPC -9» (specify the competence code):

Task

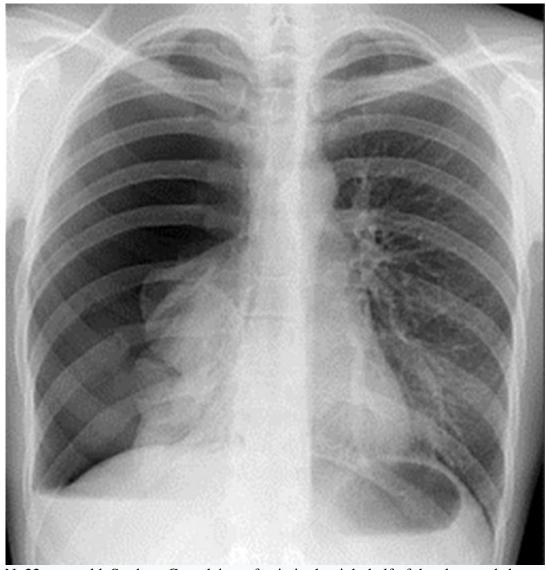

Patient N, 22 years old. Student. Complaints of pain in the right half of the chest and shortness of breath after the injury

- 1. Name the research method
- 2. Formulate and justify the hypothetical conclusion

#### 5. The content of the assessment tools of mid-term assessment

Intermediate certification is carried out in the form of testing (30 test items out of 60, randomized sample) and one situational task.

- 5.1.1. Test tasks (UC-1, GPC-1, GPC -2, GPC -5, GPC -9) are given in section 4.1.
- 5.1.2. Situational tasks (UC-1, GPC-1, GPC -2, GPC -5, GPC -9) are given in section 4.2.

### 6. Criteria for evaluating learning outcomes

For the credit (example)

I coming outcomes	Evaluation criteria	
Learning outcomes	Not passed	Passed

Completeness of knowledge	The level of knowledge is below the minimum requirements. There were bad mistakes.	The level of knowledge in the volume corresponding to the training program.  Minor mistakes may be made
Availability of skills	Basic skills are not demonstrated when solving standard tasks. There were bad mistakes.	Basic skills are demonstrated. Typical tasks have been solved, all tasks have been completed. Minor mistakes may be made.
Availability of skills (possession of experience)	Basic skills are not demonstrated when solving standard tasks. There were bad mistakes.	Basic skills in solving standard tasks are demonstrated. Minor mistakes may be made.
Motivation (personal attitude)	Educational activity and motivation are poorly expressed, there is no willingness to solve the tasks qualitatively	Educational activity and motivation are manifested, readiness to perform assigned tasks is demonstrated.
Characteristics of competence formation*	The competence is not fully formed. The available knowledge and skills are not enough to solve practical (professional) tasks. Repeated training is required	The competence developed meets the requirements. The available knowledge, skills and motivation are generally sufficient to solve practical (professional) tasks.
The level of competence formation*	Low	Medium/High

<sup>\* -</sup> not provided for postgraduate programs

## For testing:

Rating "5" (Excellent) - points (100-90%)

Rating "4" (Good) - points (89-80%)

Grade "3" (Satisfactory) - points (79-70%)

Less than 70% - Unsatisfactory - Grade "2"

### Developer(s):

Maslennikova A.V., Doctor of Medical Sciences, Head of the Department of Oncology, Radiation Therapy and Radiation Diagnostics